

CORRESPONDENCE

This department is for the publication of informal communications that are of interest because they are informative and stimulating, and for the discussion of controversial matters. The mandate of this JOURNAL is to disseminate information relating to leprosy in particular and also other mycobacterial diseases. Dissident comment or interpretation on published research is of course valid, but personality attacks on individuals would seem unnecessary. Political comments, valid or not, also are unwelcome. They might result in interference with the distribution of the JOURNAL and thus interfere with its prime purpose.

A Case of Borderline Tuberculoid Leprosy
Presenting with Papulonodular Lesions

TO THE EDITOR:

A classical borderline tuberculoid leprosy patient¹ usually presents with macules or plaques resembling tuberculoid leprosy but the lesions are more in number with a lesser degree of dryness, hair loss, and sensory loss. Recently, we encountered an interesting case of borderline tuberculoid leprosy with characteristic skin histopathology, presenting

with innumerable plaques, papules, and nodules.

The patient, a 50-year-old man, was referred to our hospital with eruptions all over the body of 2 months' duration. There was no history of contact or of having taken antileprosy treatment. On examination, the patient had innumerable plaques, papules, and nodules all over the body, more on the



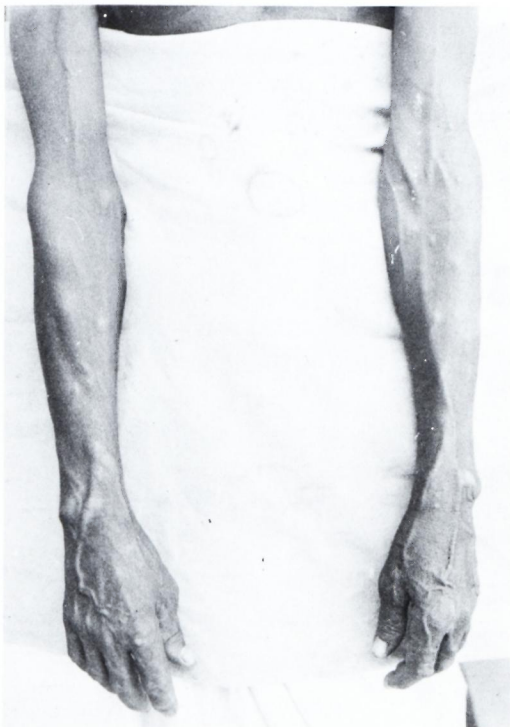

FIG. 1. Plaques and nodules on both upper limbs.



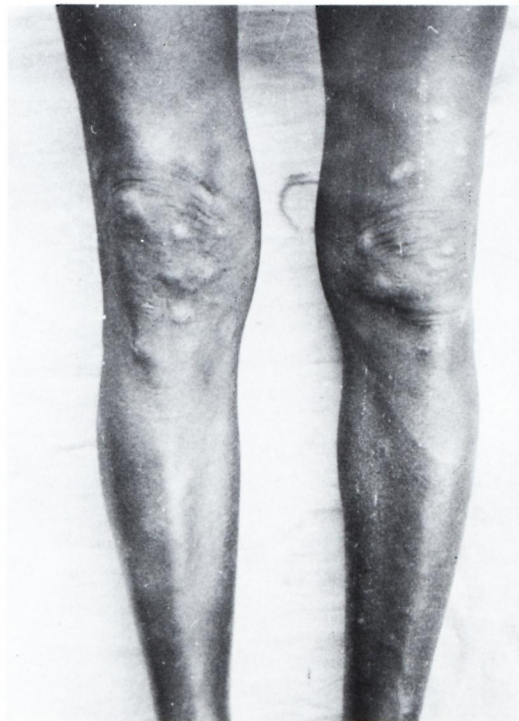

FIG. 2. Plaques, nodules, and macules on both lower limbs.



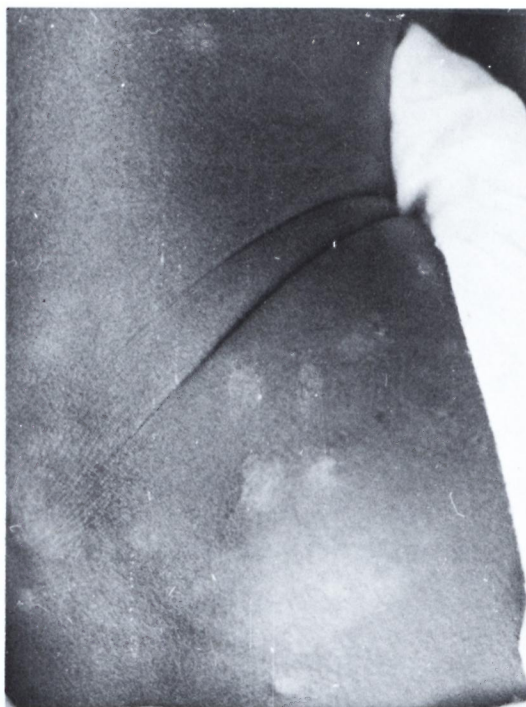

FIG. 3. Plaques on the buttocks.

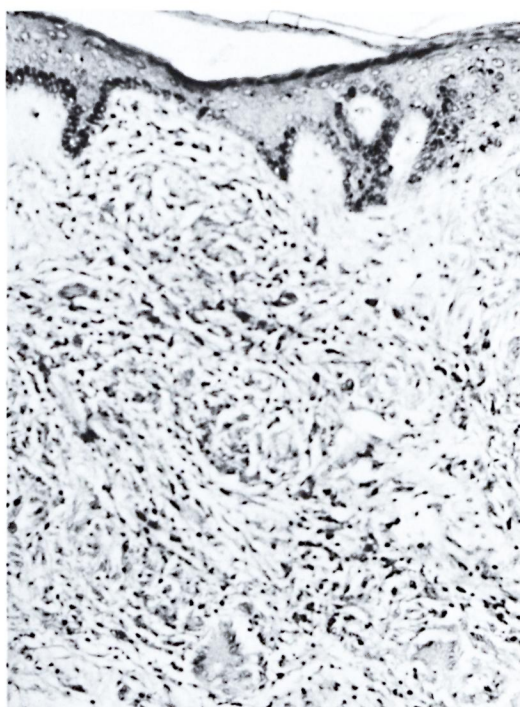

FIG. 4. Skin biopsy showing classical features of BT leprosy (H&E $\times 40$).

extremities, varying in size from 0.3 cm to 1.5 cm in diameter (Figs. 1, 2, and 3). Nodules were also present on both ears. The plaques were well defined and erythematous. A few hypopigmented macules were seen on the lower limbs (Fig. 2). There was no sensory loss on either the skin lesions or in the glove-and-stockings area. There was no nerve thickening.

Slit-skin smears for acid-fast bacilli were done twice and were found negative. A lepromin test was positive with a late reading of 9 mm. Biopsies taken from a plaque and a nodule at two different sites revealed a normal epidermis with extensive epithelioid and giant-cell granulomas with moderate lymphocytic infiltration in the dermis. There was partial destruction of appendages and nerves. Acid-fast staining (hematoxylin and eosin) was positive with a bacterial index of 1+ to 2+ (Fig. 4). A diagnosis of borderline tuberculoid Hansen's disease was made.

In conclusion, this patient presented with a generalized skin disease clinically consistent with lepromatous leprosy. However, skin smears were negative and skin biopsy showed the characteristic picture of bor-

derline tuberculoid leprosy. The positive lepromin test also indicates an intact cell-mediated immune response to *Mycobacterium leprae*. Although there is no histological evidence to prove that this disease started as lepromatous leprosy, taking into consideration the generalized papulonodular disease we presume that the patient would have upgraded to borderline tuberculoid leprosy from the lepromatous end of the spectrum.

—A. Ramachandran, M.D.

Assistant Director (Clinical)

—Rita Laxman, M.D.

Assistant Director (Pathology)
Central Leprosy Teaching and
Research Institute
Chengalpattu 603001
Tamil Nadu, India

REFERENCES

1. RIDLEY, D. S. and JOPLING, W. H. Classification of leprosy according to immunity; a five-group system. *Int. J. Lepr.* 34 (1966) 255–273.